Indirect Rectus Femoris Injury Mechanisms in Professional Soccer Players: Video Analysis and Magnetic Resonance Imaging Findings

Aleksi Jokela, BM,*† Sandra Mechó, MD,‡ Giulio Pasta, MD,§ Pavel Pleshkov, MD, DPT,¶ Alvaro García-Romero-Pérez, PT, MSc, PhD,||** Stefano Mazzoni, MD, PhD,†† Jussi Kosola, MD, PhD,‡‡§§ Filippo Vittadini, MD,¶¶ Javier Yanguas, MD, PhD,‡ Ricard Pruna, MD, PhD,‡ Xavier Valle, MD,‡ and Lasse Lempainen, MD, PhD‡‡||||***

Abstract

Objective: To describe injury mechanisms and magnetic resonance imaging (MRI) findings in acute rectus femoris (RF) injuries of soccer players using a systematic video analysis. **Design:** Descriptive case series study of consecutive RF injuries from November 2017 to July 2022. **Setting:** Two specialized sports medicine hospitals. **Participants:** Professional male soccer players aged between 18 and 40 years, referred for injury assessment within 7 days after a RF injury, with an available video footage of the injury and a positive finding on an MRI. **Independent Variables:** Rectus femoris injury mechanisms (specific scoring based on standardized models) in relation to RF muscle injury MRI findings. **Main Outcome Measures:** Rectus femoris injury mechanism (playing situation, player/opponent behavior, movement, and biomechanics), location of injury in MRI. **Results:** Twenty videos of RF injuries in 19 professional male soccer players were analyzed. Three different injury mechanisms were seen: kicking (80%), sprinting (10%), and change of direction (10%). Isolated single-tendon injuries were found in 60% of the injuries. Of the kicking injuries, 62.5% included complete tendon ruptures, whereas both running injuries and none of the change of direction injuries were complete ruptures. The direct tendon was involved in 33% of the isolated injuries, and the common tendon was affected in all combined injuries. **Conclusions:** Rectus femoris injuries typically occur during kicking among football players. Most of the RF injuries involve a complete rupture of at least one tendon. Kicking injuries can also affect the supporting leg, and sprinting can cause a complete tendon rupture, whereas change of direction seems not to lead to complete ruptures.

Key Words: rectus femoris, muscle injuries, injury mechanism, video analysis, magnetic resonance imaging, single tendon (*Clin J Sport Med* 2023;00:1–8)

INTRODUCTION

Quadriceps muscle injuries are common in sports requiring sprinting and kicking. ^{1–5} In football, thigh muscle injuries are the most common injuries, rectus femoris (RF) being the most frequent location in the quadriceps ^{4,6–9}

Submitted for publication August 14, 2022; accepted January 24, 2023.

From the "Faculty of Medicine, University of Turku, Turku, Finland; †Department of Orthopaedics and Traumatology, Turku University Hospital, Turku, Finland; †FC Barcelona, Medical Department, Barcelona, Spain; §Medical Department, Parma Calcio, Parma, Italy; *FC Zenit, St. Petersburg, Russia; "Watford FC, Injury Prevention and Rehabilitation Department, Watford, England; "Physiotherapy Department, Universidad Camilo José Cela, Madrid, Spain; ††Football Club AC Milan, Milan, Italy; ††Department of Physical Activity and Health, Paavo Nurmi Centre, University of Turku, Turku, Finland; §\$Department of Orthopaedics and Traumatology, Kanta-Häme Central Hospital, Hämeenlinna, Finland; †¶Venezia Football Club, Venice, Italy; |||FinnOrthopaedics/Hospital Pihlajalinna, Turku, Finland; and "Ripoll y De Prado, FIFA Medical Centre of Excellence, Madrid, Spain.

The authors report no conflicts of interest.

Corresponding Author: Lasse Lempainen, Department of Orthopaedic Sports Medicine, FinnOrthopaedics, Hospital Pihlajalinna, Joukahaisenkatu 9, 20520 Turku, Finland (lasse.lempainen@utu.fi).

Supplemental digital content is available for this article. Direct URL citations appear in the printed text and are provided in the HTML and PDF versions of this article on the journal's Web site (www.cjsportmed.com).

Copyright © 2023 The Author(s). Published by Wolters Kluwer Health, Inc.. This is an open access article distributed under the Creative Commons Attribution License 4. 0 (CCBY), which permits unrestricted use, distribution, and reproduction in any medium, provided the original work is properly cited.

http://dx.doi.org/10.1097/JSM.000000000001131

When deciding the best treatment for a muscle injury, a correct diagnosis and injury classification are the first steps. A full comprehension of the muscle belly affected, the injury location, and an evaluation of the connective tissue damage are the basis for designing the treatment. The most common treatment approach for RF injuries is nonoperative, but there are certain indications in which surgical treatment should be considered. S,12-15

Understanding newly discovered anatomical structures of the RF can aid in diagnosis and treatment. It is well known that the proximal myotendinous junction (MTJ) has 2 origins, the direct and the indirect head. 16 The direct head arises from the anterior-inferior iliac spine, and the indirect head arises from the superior acetabular ridge and the posterolateral aspect of the hip joint capsule. ¹⁶ The 2 tendons blend and form a conjoined tendon (CT) about 2 cm distal to their origin, with the direct head located at the superficial part of the CT. ¹⁶ Each tendon maintains a separate structure, with 10% to 20% of fibers decussating.¹⁶ After the CT, the direct head extends distally on the surface of the muscle for one-third of the belly's length, and the indirect portion becomes intramuscular and extends about two-thirds of the muscle length. The distal MTJ extends for the distal two-thirds of the muscle belly length, and it is located in the dorsal surface of the belly. 16

When it comes to the lesser-known anatomy of the RF, it has been recently shown that there is a third membranous

A. Jokela et al. (2023) Clin J Sport Med

origin, which connects the CT to the anterior–superior iliac spine.¹⁷ In addition, the existence of a third head of the RF extending from the inferior edge of the indirect tendon to the greater trochanter blending with the gluteus minimus has been described by Tubbs et al.¹⁸ This anatomical variant was present in 83% of the thighs dissected in their study. These 2 newly discovered structures, the third membranous origin and the third head of the RF, should be considered in future algorithms used to diagnose RF injuries.

Indirect injury mechanisms may be multifactorial, but kicking and sprinting have been described as the main actions involved in RF injuries. ^{19,20} Kicking has been found to be an important mechanism related to complete tears and injuries occurring at the proximal free tendon.²⁰ Understanding the injury mechanisms and injury-inciting events is crucial to develop prevention methods for sports injuries.²¹ In describing injury mechanisms, athlete interviews are a simple way to reach large sample sizes, but they also present limitations; these include the lack of a precise definition of the injury moments and the lack of ability of the injured players to comprehend and recall reliably what actually happened when the injury occurred. 22 Video footage of injury, with frame-by-frame slow motion and video stoppage, can provide a precise description of the factors leading to an injury, and the value of such video analysis has been demonstrated for other sports injuries.^{23–26}

Although the main mechanisms of RF injuries have been described in the literature, no previous video analysis studies, combined with magnetic resonance imaging (MRI) findings, have been published to our knowledge. There is a need for accurate information about the RF injury mechanisms and patterns, so that more efficient injury prevention, diagnostics, and management can be developed. The main aim of this study was to describe the mechanisms, situational patterns, biomechanics, and MRI findings related to RF injuries in professional male soccer players using a systematic video analysis.

METHODS

Subjects

Professional male soccer players with an acute RF injury were consecutively included from 2 private departments at specialized sports medicine hospitals in Finland and Spain from November 2017 to July 2022. The inclusion criteria were as follows: professional male soccer player (aged 18-40 years), with initial and acute onset anterior thigh pain occurred while training or competing. In addition, subjects had to have a confirmed RF injury on an MRI that was performed within 7 days of the date of injury as well as video footage of the injury when it occurred. The exclusion criteria were pain of nonmusculotendinous cause, inadequate quality of video footage, or refusal to allow the use of video footage.

Video Acquisition and Processing

All included RF injuries were broadcasted on television or recorded by a training crew while filming performance according to standard protocol. TV-broadcasted video footage was accessed through the teams' archiving system or through public sources. The videos were stored in an MP4 format. Injury sequences were cut, processed, and edited using Final Cut Pro V.10.5.2 and Wondershare Filmora9 V.9.5.3

software with all files converted to QuickTime (.mov), allowing frame-by-frame navigation using QuickTime player V.10.4. In a further stage in the video processing, we followed the steps presented in a study published by Serner et al.²⁶ To obtain a good demonstration of the injury situation, the video was cut from the start of the performance before the injury to a stop of the performance immediately after the injury. In addition, shorter clips were made, which included footage of the specific injury mechanism from each available camera view. This means that there was one clip of the full situation, as well as 1 to 4 additional slow motioned clips depending on the number of available camera angles, allowing easy frame-by-frame navigation.

Determination of Injury Movement

Each injury situation was reviewed and discussed with each injured athlete to determine the specific movement and body position in which the player recalled feeling the pain. This review was performed within 24 to 48 hours of the initial injury in most cases. In addition, the assumed time of injury was estimated by 3 authors (A.J., X.V., and L.L.) based on the injury mechanism, body positions, and athlete reactions. Based on this information, the assumed exact injury frame was defined.

Video Analysis

The athletes' own narrative descriptions were reported focusing on the events leading to the injury, the actual moment of pain sensation, and their capability to continue playing/training/performing.

Based on a comprehensive model for injury causation²¹ and standardized scoring forms,^{23–26} a specific RF questionnaire was developed to describe accurately the injury mechanism and the events leading up to the injury. Two authors (A.J. and X.V.) were asked to complete the standardized form involving specific questions about the playing situation, player/opponent behavior, movement, and biomechanical body positions at the defined injury moment (see File 1, Supplemental Digital Content 1, http://links.lww.com/JSM/A364). The analysts (A.J. and X.V.) scored the videos independently. Any discrepancies in the scoring were noted and discussed in a consensus meeting, where videos were critically viewed again until a consensus was reached. Scoring was performed and analyzed using Excel 2018 (Version 16.16.27).

Muscle Magnetic Resonance Imaging Exams

All the explorations were performed by 3T MR scans, in 2 different radiology departments, on a 3T Canon Vantage Titan (Canon Medical Systems, Japan) in the FCB Magnetic Resonance Center and on a Siemens Skyra 3T MRI Scanner in the Radiology Unit of a private sports hospital in Turku, Finland. The muscle MR protocol included axial, sagittal, and coronal fat-suppressed T2-weighted sequences and axial and coronal T1-weighted sequences. All the studies included the pelvis and both thighs.

Magnetic Resonance Imaging Analysis

Two experienced radiologists independently assessed all the MR images to evaluate possible lesions of the RF. In the

diagnosis, accurate interpretation was based on the general muscle lesion patterns already described in the literature 27-30 and on the extension and location of the connective tissue damage. In the cases of proximal injury, the analysis method consisted of studying the proximal MTJ complex of the RF and its distal extension of the CT, and more distally the direct portion and the central tendon (also known as the septum). In the cases with distal injury, the analysis method consisted of studying the distal MTJ of the RF following its proximal extension. Tendinous tear was identified as a hyperintense gap on T2 with a loss of tendon continuity, which could be partial or complete depending on the tendinous cross-sectional area injured. The location and amount of connective tissue damage, the presence or absence of edema, and the

characteristics of edema were used to evaluate the severity of injury. 31

ETHICAL CONSIDERATIONS

The study protocol was reviewed by the Ethics Committee of the Hospital District of Southwest Finland (ETMK 111/1801/2020). The assessment of the ethics committee was that according to Finnish law no ethical review by the regional ethics committee (Act 499/1999) was necessary or required beforehand. All included patients were informed about the study setup, they participated on a voluntary basis, and consent was acquired from all athletes at inclusion according to the Declaration of Helsinki.

Case	Action at Injury	Concurrent Movement	If Kicking: Type/Ball Impact/Ball Moving/ Kicking Leg Injured	If Running: Speed	If Changing Direction: Angle/ Direction	Balance	Contact: Type/ When	MRI Finding (Complete Ruptures Bolded)	
Kicking									
1	Kicking	Running	Cross/side foot/yes/yes	High	_	No	_	IT + CT	
2	Kicking	Running	Shot on goal/side foot/ yes/yes	High	_	Yes	_	DT	
3	Kicking	Jogging	Shot on goal/side foot/ yes/yes	Low	_	Yes	_	Distal MTJ	
4	Kicking	Jogging	Shot on goal/instep/yes/ yes	Low	_	Yes	_	IT + CT + DDP	
5	Kicking	Jogging	Clearing/instep/no/yes	Low	_	Yes	_	CT + DDP + CS	
6	Kicking	Jogging	Shot on goal/instep/yes/ no	Low	_	No	_	CS	
7	Kicking	Jogging	Goal kick/instep/no/yes	Moderate	_	Yes	_	DT	
8	Kicking	Running	Shot on goal/instep/yes/ no	High	_	No	_	Distal MTJ	
9	Kicking	Jogging	Cross/instep/yes/yes	Low	_	Yes	_	CT	
10	Kicking	Jogging	Goal kick/instep/no/yes	Low	_	Yes	_	СТ	
11	Kicking	Jogging	Long pass/side foot/yes/ yes	Low	_	Yes	_	DT + IT + CT	
12	Kicking	Walking	Clearing/instep/yes/yes	Low	_	Yes	_	DT	
13	Kicking	Jogging	Goal kick/instep/no/yes	Low	_	Yes	_	DT	
14	Kicking	Maximal sprinting	Clearing/toe kick/yes/yes	Very high	_	Yes	_	Distal MTJ	
15	Kicking	Running	Long pass/side foot/yes/ yes	High	_	Yes	_	IT + CT	
16	Kicking	Running	Shot on goal/Side foot/ yes/yes	High	_	Yes	_	IT + CT + DDP	
Running									
17	Running (in speed)	Maximal sprinting	_	Very high	_	Yes	Indirect, shoulder/ before the injury	IT + CT	
18	Running (in speed)	Maximal sprinting	_	Very high	_	No	_	СТ	
Change of direction									
19	Change of direction	Standing	_	High	<45 degrees/toward injured side	No	_	CS	
20	Change of direction	Running	_	High	>90 degrees/toward uninjured side	No	Indirect, shoulder/ before the injury	CT + DDP	

A. Jokela et al. (2023)



Figure 1. A: kicking, B: sprinting, C: change of direction.

RESULTS

Subjects

Twenty videos of acute RF injuries of 19 professional male soccer players met the inclusion criteria. One of the included athletes had a recurrence of the injury 8 weeks after the initial injury. Therefore, 20 cases were included (median age: 24.5 years, range 18-38 years). Of the 19 athletes, there were 4 goalkeepers and 15 outfield players. The characteristics of each case are presented in Table 1.

Injury Mechanisms

Three different injury mechanisms were seen in the video analysis: kicking (80%), sprinting (10%), and change of direction (10%). The examples of the injury mechanisms can be found in Figure 1. Video examples of all 3 mechanisms are presented in see File 1, Supplemental Digital Content 2 to 4 (see Files 2 to 4, http://links.lww.com/JSM/A365, http://links.lww.com/JSM/A367). In kicking injuries, the type of kick varied, and the ball impact occurred at the instep in 56% of the cases, whereas in 38% of

TABLE 2. Biomechanical Characteristics of the Cases						
Injury Action	Rapid Change of Movement Involving Hip Extension to Hip Flexion	Rapid Change of Movement Involving Hip Flexion to Hip Extension	Rapid Change of Movement Involving Knee Flexion to Knee Extension	Rapid Change of Movement Involving Knee Extension to Knee Flexion	Open Chain	Closed Chain
Kicking (with injured leg)	14/14	0/14	14/14	0/14	14/14	0/14
Kicking (with uninjured leg)	0/2	2/2	0/2	2/2	0/2	2/2
Running	N/A	N/A	N/A	N/A	N/A	N/A
Change of direction	0/2	1/2	0/2	1/2	0/2	2/2
N/A, not available.						

MRI Finding	Kicking	Running	Change of Direction	Total
Isolated injuries	10	1	1	12
DT	4	_	_	4
IT	_	_	_	_
CT	2	1	_	3
DDP	_	_	_	_
CS	1*	_	1	2
Distal MTJ	3†	_	_	3
Combined injuries	6	1	1	8
IT + CT	2	1	_	3
IT + CT + DDP	2	_	_	2
CT + DDP + CS	1	_	_	1
CT + DDP	_	_	1	1
DT + IT + CT	1	_	_	1
Complete‡/partial	10/6	2/0	0/2	12/8

^{*} The supporting leg was injured in this case.

the cases, the player kicked the ball with his side foot. In 2 cases, the player injured his supporting leg while executing a kick involving a rapid change of movement from hip flexion to extension and knee extension to flexion. The rest of the kicking injuries involved a rapid change of movement from hip extension to flexion and knee flexion to extension. Both sprinting-type injuries occurred during maximal sprinting at a very high speed. Both change of direction injuries occurred during the handling of the ball, one involved an angle of <45 degrees toward the injured side, and the other an angle of >90 degrees toward the uninjured side. All players were able to determine the situation and movement causing the pain in the RF area. Descriptive information on the biomechanics in each case are presented in Table 2.

Magnetic Resonance Imaging Findings

Findings of MRI with the corresponding injury mechanisms are presented in Table 3. In total, 12 injuries were isolated single-tendon injuries (4 DT, 3 CT, 2 CS, 3 distal MTJ), whereas 8 cases involved combined injuries. In 12 cases, the rupture was classified as complete and as partial in 8 cases. The examples of the MRI findings are presented in Figure 2. The illustration of the locations of injuries and their relation to injury mechanism and injury type is presented in Figure 3.

DISCUSSION

Our findings confirm the knowledge that RF injuries usually occur during activity requiring eccentric muscle action, such as kicking and sprinting. We demonstrated that systematic video analysis is very accurate way to evaluate RF injury mechanisms, which helps to deepen the understanding of the multifactorial etiology of these injuries. The injury was most commonly located in the common tendon of the proximal RF MTJ, but injuries to the distal MTJ were also found. To our knowledge, this is the first study investigating RF injury mechanisms in detail by using video analysis combined with MRI findings.

Based on the findings of this study, we suggest that video analysis can be an excellent tool when assessing acute RF injuries, understanding the details of the injury mechanisms, developing preventive strategies, and remote consultation between the clinicians.

Kicking Injury Mechanisms

There is no clear evidence as regards the details of RF injury mechanisms because previous studies using accurate methods to investigate injury patterns are lacking. In this study, kicking was the most common injury mechanism, which is in contrast with previous studies concerning the association between an RF injury and the injury mechanism.^{6,20} Geiss Santos et al²⁰ recently found that there is an association between a kicking injury mechanism and complete RF ruptures and an injury to the proximal free tendon. In the study performed by Geiss Santos et al,²⁰ the injury mechanism was classified as kicking if the injury occurred during a kicking action and no detailed analysis or objective confirmation of the injury mechanism was used. In other previous studies concerning MRI-confirmed RF injuries, the injury mechanism has not been detailed.^{1,3,7}

To understand the details of RF injury mechanisms, it is essential to be aware of the basics of biomechanics during kicking. A kicking motion begins with the back-swing phase (early swing phase) during which the RF works eccentrically as it acts to decelerate the hip extension and knee flexion. ^{32,33} During the early part of the forward-swing phase (wind-up phase), the hip starts to flex, whereas the knee is still flexing while the RF is contracted eccentrically to prevent excessive knee flexion. ³⁴ Subsequently, the angular velocity starts to increase in both the thigh and lower leg until the angular velocity of the thigh reaches its maximum at 75% of the total swing time. ³² Lower leg angular velocity keeps increasing until the ball contact, during which the RF is in a relatively shortened state and the knee is extended. ³² Mendiguchia et al ¹⁹ suggested that during the wind-up phase, the RF is prone to injury due to the greater angular velocities and greater knee flexion.

[†] The supporting leg was injured in one of the cases.

[‡] The combined injury was classified as complete, if it included at least one complete tendon rupture.

CS, central septum; DT, direct tendon; DDP, distal direct portion; IT, indirect tendon.

A. Jokela et al. (2023) Clin J Sport Med

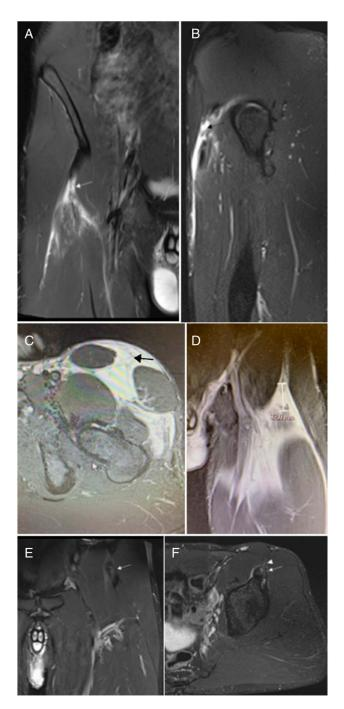

Figure 2. A: Coronal fat saturated proton density image that shows a complete rupture of the right RF common tendon. There is a gap of connective tissue (arrow), slight lost of tendinous tension, and loss of pennation angle. B: Sagittal fat saturated proton density image that shows the complete rupture of the common tendon (arrow). C: Axial fat saturated proton density image that shows the absence of left RF due to a complete rupture of the proximal tendinous complex (arrow). D: Coronal fat saturated proton density image where there is a distal retraction of the left RF of 3 cm. E and F: Coronal (E) and axial (F) fat saturated proton density images that show a hypertrophic and heterogeneous callus of the left RF direct tendon (arrow). The membrane that communicates the common tendon with the anterosuperior iliac spine is also thick with scar changes (arrowhead).

The most frequently used soccer kicks are the full-instep kick ("full kick") and the inside-of-the-foot passing shot ("pass kick"). In the full kick, the ball is hit by the

medial–superior part of the instep, and it is normally used to generate a fast ball speed.³³ In the pass kick, instead, the ball is hit by the medial portion of the foot, and the main priority is to kick the ball more precisely.³³ Levanon et al showed that in the pass kick, the thigh remains in an externally rotated orientation throughout the kicking motion, whereas in the full kick, the thigh is initially in an externally rotated orientation and subsequently rotates counterclockwise facing almost directly forward until the ball impact. However, in both the full kick and pass kick, most of the speed of the foot during the ball impact is still generated through the knee's extension.³³ In our sample, 56% of the kicking injuries occurred during a full kick, 38% during a pass kick, and 6% during a toe kick.

Ten of the kicking injuries included complete ruptures of at least one tendon. Ten injuries were located in the proximal free tendon, 3 in the distal MTI, and 3 in the proximal MTJ and/or intramuscular tendon. These findings are in line with the study of Geiss Santos et al, in which the findings showed kicking as being related to complete ruptures and injuries occurring in the proximal free tendon.²⁰ In this study, 2 of the 16 kicking injuries affected the supporting leg, which is an example of the accuracy of the video analysis as Geiss Santos et al did not report whether the RF injuries during kicking affected the kicking or supporting leg. We suggest that the athlete's own recollection or the medical staff report based on eyewitnesses are not as accurate ways to evaluate injury mechanisms as video analysis. If video footage of an injury is available, it should always be used because it offers objective and detailed evidence of the injury mechanism, which makes the diagnosis, rehabilitation, and prevention easier.

Nonkicking Injury Mechanisms

In this study, 4 injuries occurred during sprinting or a change of direction. Mendiguchia et al¹⁹ described that RF injuries can occur during sprinting, especially during acceleration or deceleration. They suggested that high angular velocities of the hip and knee during the swing phase combined with high eccentric activity make the RF more prone to injury. During sprinting, the maximum length of the RF occurs during the swing phase and takes place at approximately 55% of the sprint cycle, between the peak hip extension (40%) and the maximal knee and hip flexion (65%).³⁵ Conversely, soccer players often make sudden movements by changing direction, decelerating, or stopping rapidly. In these actions, the breaking forces from deceleration create high eccentric load and must be rapidly absorbed throughout the muscles in the lower limb. This can lead to injury.³⁶

Clinical Aspects

Based on the authors' clinical experience, soccer players with RF injuries are often able to run, jump, sprint, and make rapid changes of direction without any discomfort after 4 weeks of rehabilitation, but kicking the ball is still painful and very easily leads to reinjuries. Therefore, the main concern with a soccer player suffering from the RF injury is the ball contact, mainly kicking and passing. Kicking the ball in soccer is an action requiring great explosive forces with much of the work performed eccentrically making it logically

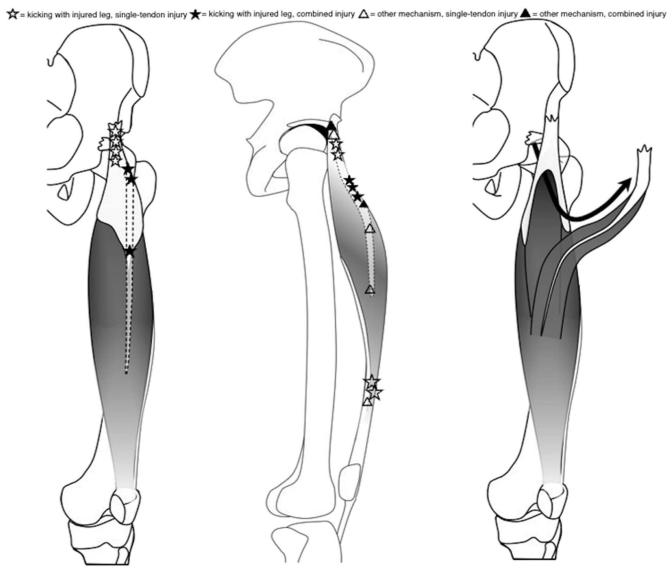

Figure 3. Locations of injuries and their relation to injury mechanism and injury type.

an injury prone activity. In addition to primary RF injuries, reinjuries are also likely to happen when kicking the ball. Thus, in the case of acute RF injury, careful rehabilitation planning and an awareness of the reinjury risk factors are highly recommended.

Video analysis of injury mechanisms can reveal individual risk factors, such as injury-prone technique during running or kicking, which can be taken into consideration when developing preventive strategies for RF injuries. Video analysis is also a helpful tool in diagnostics because kicking more often leads to complete RF ruptures and injuries to the free tendon. However, we showed that sprinting-type RF injuries can also lead to complete ruptures of the free tendon. It is essential to know that other more untypical injury mechanisms also occur, and these can as well cause some of the more severe injury patterns. Knowledge about the relationship between injury mechanisms and injury types is crucial when making treatment decisions because the severity and location of the injury is significant when deciding whether the injury is treated surgically or conservatively.

Limitations

Some obvious limitations can be identified in this study involving the relatively small sample size. However, the injury situations described in this study were consistent with the findings of the previous literature, and the purpose of the study was to provide further and more specific information about RF injury mechanisms causing different injury types using video analysis and MRI findings. In addition, all cases included in this study were indirect muscle strain injuries. Despite being so common in soccer, direct contusion injuries to the anterior thigh were not included in this study because the mechanisms of such injuries are quite straightforward, whereas the RF strain injury mechanisms have not been completely solved, and there is a considerable need the for development of prevention strategies in this field. In addition, one case was a confirmed reinjury, which has to be taken into account in evaluating the correlation between injury mechanism and injury type. Finally, the validity of the defined injury moment was based on the athletes' recollections and slowmotion video footage; nevertheless, it is still difficult to be A. Jokela et al. (2023) Clin J Sport Med

certain that the injury occurred at the exact described moment. Despite the limitations mentioned, a detailed video analysis of authentic injury situations seems to offer more specific and accurate information about injury mechanisms and provides reliable evidence of the injury patterns. Further research on acute muscle injury mechanisms using video analysis is suggested.

CONCLUSIONS

In this study, we present the detailed video analysis regarding different RF injury mechanisms combined with MRI findings. Injury patterns can be categorized into kicking, sprinting, and change of direction, during which indirect forces can cause severe RF injuries. We found that not only kicking but also sprinting can cause complete proximal tendon ruptures, whereas change of direction caused only partial ruptures. This study highlights the value of video analysis in the everyday clinical practice of sports physician.

References

- Brophy RH, Wright RW, Powell JW, et al. Injuries to kickers in American football: the National football league experience. Am J Sports Med. 2010; 38:1166–1173.
- 2. Orchard J, Seward H. Epidemiology of injuries in the Australian football league, seasons 1997-2000. *Br J Sports Med*. 2002;36:39–44.
- Eckard TG, Kerr ZY, Padua DA, et al. Epidemiology of quadriceps strains in National collegiate athletic association athletes, 2009-2010 through 2014-2015. J Athletic Train. 2017;52:474-481.
- Ekstrand J, Hägglund M, Waldén M. Epidemiology of muscle injuries in professional football (soccer). Am J Sports Med. 2011;39:1226–1232.
- Lempainen L, Mechó S, Valle X, et al. Management of anterior thigh injuries in soccer players: practical guide. BMC Sports Sci Med Rehabil. 2022;14:41.
- Woods C, Hawkins R, Hulse M, et al. The Football Association Medical Research Programme: an audit of injuries in professional football–analysis of preseason injuries. Br J Sports Med. 2002;36:436–441.
- Cross TM, Gibbs N, Houang MT, et al. Acute quadriceps muscle strains: magnetic resonance imaging features and prognosis. Am J Sports Med. 2004;32:710–719.
- 8. Speer KP, Lohnes J, Garrett WE. Radiographic imaging of muscle strain injury. *Am J Sports Med.* 1993;21:89–96.
- Waldén M, Hägglund M, Ekstrand J. UEFA Champions League study: a prospective study of injuries in professional football during the 2001-2002 season. Br J Sports Med. 2005;39:542–546.
- Valle X, Mechó S, Alentorn-Geli E, et al. Return to play prediction accuracy of the MLG-R classification system for hamstring injuries in football players: a machine learning approach. Sports Med. 2022;52: 2271–2282.
- Lempainen L, Kosola J, Pruna R, et al. Tears of biceps femoris, semimembranosus, and semitendinosus are not equal-a new individual muscle-tendon concept in athletes. Scand J Surg. 2021;110:483–491.
- 12. Kary JM. Diagnosis and management of quadriceps strains and contusions. Curr Rev Musculoskelet Med. 2010;3:26-31.
- Lempainen L, Kosola J, Pruna R, et al. Operative treatment of proximal rectus femoris injuries in professional soccer players: a series of 19 cases. Orthopaedic J Sports Med. 2018;6:232596711879882.

 Sonnery-Cottet B, Barbosa NC, Tuteja S, et al. Surgical management of rectus femoris avulsion among professional soccer players. Orthopaedic J Sports Med. 2017;5:232596711668394.

- 15. Järvinen TAH, Järvinen TLN, Kääriäinen M, et al. Muscle injuries: biology and treatment. *Am J Sports Med*. 2005;33:745–764.
- Hasselman CT, Best TM, Hughes C, et al. An explanation for various rectus femoris strain injuries using previously undescribed muscle architecture. Am J Sports Med. 1995;23:493–499.
- 17. Mechó S, Iriarte I, Pruna R, et al. A newly discovered membrane at the origin of the proximal tendinous complex of the rectus femoris. *Surg Radiologic Anat.* 2022;44:835–843.
- 18. Tubbs RS, Stetler W, Savage AJ, et al. Does a third head of the rectus femoris muscle exist? *Folia Morphologica*. 2006;65:377–380.
- Mendiguchia J, Alentorn-Geli E, Idoate F, et al. Rectus femoris muscle injuries in football: a clinically relevant review of mechanisms of injury, risk factors and preventive strategies. Br J Sports Med. 2013;47:359–366.
- Geiss Santos RC, Van Hellemnondt F, Yamashiro E, et al. Association between injury mechanisms and magnetic resonance imaging findings in rectus femoris injuries in 105 professional football players. *Clin J Sport Med*. 2021;32:e430–e435.
- 21. Bahr R, Krosshaug T. Understanding injury mechanisms: a key component of preventing injuries in sport. *Br J Sports Med.* 2005;39: 324–329.
- Krosshaug T, Andersen TE, Olsen O-EO, et al. Research approaches to describe the mechanisms of injuries in sport: limitations and possibilities. *Br J Sports Med*. 2005;39:330–339.
- 23. Klein C, Luig P, Henke T, et al. Nine typical injury patterns in German professional male football (soccer): a systematic visual video analysis of 345 match injuries. *Br J Sports Med.* 2020;55:390–396.
- Andersen TE, Tenga A, Engebretsen L, et al. Video analysis of injuries and incidents in Norwegian professional football. *Br J Sports Med*. 2004;38: 626–631.
- Della Villa F, Buckthorpe M, Grassi A, et al. Systematic video analysis of ACL injuries in professional male football (soccer): injury mechanisms, situational patterns and biomechanics study on 134 consecutive cases. Br J Sports Med. 2020;54:1423–1432.
- Serner A, Mosler AB, Tol JL, et al. Mechanisms of acute adductor longus injuries in male football players: a systematic visual video analysis. Br J Sports Med. 2019;53:158–164.
- Isern-Kebschull J, Mechó S, Pruna R, et al. Sports-related lower limb muscle injuries: pattern recognition approach and MRI review. *Insights into Imaging*. 2020;11:108.
- Flores DV, Mejía Gómez C, Estrada-Castrillón M, et al. MR imaging of muscle trauma: anatomy, biomechanics, pathophysiology, and imaging appearance. *Radiographics*. 2018;38:124–148.
- Guermazi A, Roemer FW, Robinson P, et al. Imaging of muscle injuries in sports medicine: sports imaging series. *Radiology*. 2017;282:646–663.
- 30. Lee JC, Mitchell AWM, Healy JC. Imaging of muscle injury in the elite athlete. *Br J Radiol*. 2012;85:1173–1185.
- Valle X, Alentorn-Geli E, Tol JL, et al. Muscle injuries in sports: a new evidence-informed and expert consensus-based classification with clinical application. Sports Med. 2017;47:1241–1253.
- 32. Nunome H, Ikegami Y, Kozakai R, et al. Segmental dynamics of soccer instep kicking with the preferred and non-preferred leg. *J Sports Sci.* 2006; 24:529–541.
- 33. Levanon J, Dapena J. Comparison of the kinematics of the full-instep and pass kicks in soccer. *Med Sci Sports Exerc.* 1998;30:917–927.
- 34. Lees A, Nolan L. The biomechanics of soccer: a review. *J Sports Sci.* 1998; 16:211–234
- Riley PO, Franz J, Dicharry J, et al. Changes in hip joint muscle-tendon lengths with mode of locomotion. Gait & Posture. 2010;31:279–283.
- 36. Hewit J, Cronin J, Button C, Hume P. Understanding deceleration in sport. *Strength Conditioning J.* 2011;33:47–52.